Autoimmunity Reviews xxx (2012) xxx–xxx

Contents lists available at SciVerse ScienceDirect

Autoimmunity Reviews

journal homepage: www.elsevier.com/locate/autrev

Review

Cogan's syndrome: An autoimmune inner ear disease

A. Greco [a,*], A. Gallo [a], M. Fusconi [a], G. Magliulo [a], R. Turchetta [b], C. Marinelli [a], G.F. Macri [a], A. De Virgilio [a], M. de Vincentiis [a]

[a] ENT Department, Policlinico "Umberto I", University of Rome "Sapienza", Italy
[b] Audiology Department, Policlinico "Umberto I", University of Rome "Sapienza", Italy

ARTICLE INFO

Article history:
Received 6 July 2012
Accepted 18 July 2012
Available online xxxx

Keywords:
Cogan's syndrome
Autoimmune inner ear diseases
Vasculitis
Anti-neutrophil cytoplasmic auto-antibody
Autoimmunity
Aetiopathogenesis
Therapy

ABSTRACT

Objectives: The objective of our study was to review our current knowledge of the aetiopathogenesis of Cogan's syndrome, including viral infection and autoimmunity, and to discuss disease pathogenesis with relevance to pharmacotherapy.
Systematic review methodology: Relevant publications on the aetiopathogenesis and pharmacotherapy of Cogan's syndrome from 1945 to 2012 were analysed.
Results and conclusions: Cogan's syndrome is a rare autoimmune vasculitis, and its pathogenesis is unknown. Infection, but primarily autoimmunity, may play contributing roles in the pathogenesis of this disease. It is characterised by ocular and audiovestibular symptoms similar to those of Meniere's syndrome. Approximately 70% of patients have systemic disease, of which vasculitis is considered the pathological mechanism. The immunologic theory is based on the release of auto-antibodies against corneal, inner ear and endothelial antigens, and of anti-nuclear cytoplasmic auto-antibodies (ANCA).
Corticosteroids are the first line of treatment, and multiple immunosuppressive drugs have been tried with varying degrees of success. Tumour necrosis factor (TNF)-alpha blockers are a category of immunosuppressive agents representing a recent novel therapeutic option in Cogan's syndrome.

Contents

1. Introduction

Cogan's syndrome was first described in 1945 by an ophthalmologist, Dr David G. Cogan, who reported on a "syndrome of non-syphilitic interstitial keratitis (IK) and vestibuloauditory symptoms" that resembled Meniere's disease [1].

In addition to the ocular and audiovestibular involvement, numerous systemic manifestations were reported in 1960 by Cody and Williams in patients with Cogan's syndrome [2].

More than 100 cases of Cogan's syndrome have been reported in the literature, despite it being a rare condition that mostly affects Caucasian young adults [3]. The median age of onset is 25 years, and there is no gender-specific prevalence [4].

In 1980, Haynes et al. [5] proposed diagnostic criteria for typical and atypical Cogan's syndrome, which include a large spectrum of clinical manifestations.

Typical Cogan's syndrome is defined using Cogan's original criteria [1] with the following three conditions: (1) ocular symptoms, non-syphilitic

* Corresponding author at: Lgo Valerio Bacigalupo 32 C, 00142 Rome, Italy. Tel.: +39 347 0489852.
E-mail address: jaja1978@hotmail.it (A. Greco).

1568-9972/$ – see front matter © 2012 Elsevier B.V. All rights reserved.
http://dx.doi.org/10.1016/j.autrev.2012.07.012

IK; (2) audiovestibular symptoms similar to those of Meniere's syndrome (sudden onset of tinnitus and vertigo, accompanied by gradual hearing loss); and (3) an interval between the onset of ocular and audiovestibular manifestations of less than 2 years.

According to the criteria of Haynes et al. [5], patients with any of the following symptoms are classified as having atypical Cogan's syndrome: (1) inflammatory ocular manifestations, with or without IK; (2) typical ocular manifestations associated with audiovestibular symptoms different from Meniere-like episodes; or (3) a delay of more than 2 years between the onset of typical ocular and audiovestibular manifestations.

In addition to ocular and vestibuloauditory dysfunctions, approximately 70% of patients have underlying systemic disease for which vasculitis is considered the pathological mechanism [6].

Vasculitis has been reported; however, there are relatively few reports with a histological confirmation [7]. Although there is usually large and/or medium vessel vasculitis, any size vessel may be affected [8,9].

The most common symptoms are cardiovascular, neurological and gastrointestinal [4]. The most characteristic cardiovascular manifestation of Cogan's syndrome is aortitis with aortic insufficiency [10].

Neurological manifestations may include hemiparesis or hemiplegia due to a cerebral vascular accident and aphasia due to a transient ischaemic event [4,11,12]. Various gastrointestinal manifestations have been reported, including diarrhoea, melena and abdominal pain, sometimes related to mesenteric arteritis [13,14].

The clinical diagnosis is based on audiovestibular symptoms, ocular inflammation and nonreactive serologic tests for syphilis in the presence of histologically proven vasculitis [15]. Due to the variable onset of symptoms and the lack of specific laboratory tests, the diagnosis of Cogan's syndrome is a challenge and is often based upon a good response to corticosteroid treatment [16,17].

Radiographic studies, such as cranial computed tomography (CT) and magnetic resonance imaging (MRI), are often normal [18], though some authors have reported the presence of labyrinthine aspecific radiological abnormalities. MRI scans (gadolinium) show calcification or narrowing and soft tissue obliteration of the vestibular labyrinth and the cochlea [16].

Differential diagnoses to consider are Takayasu's arteritis, polyarteritis nodosa, Wegener's granulomatosis, giant cell arteritis, and rheumatic arthritis [4]. It is particularly difficult to distinguish between Takayasu's arteritis and the vasculitis of Cogan's syndrome in the sense that they both involve large vessel vasculitis. However, unlike Cogan's syndrome, Takayasu's arteritis does not routinely involve the eyes and ears [19].

Histopathological examination of corneal tissue and cochlea from patients with Cogan's disease also showed lymphocytic and plasma cell infiltration, suggesting a cell-mediated reaction [20].

2. Aetiology

The aetiology and pathogenesis of Cogan's syndrome are unknown. Initially, the disease was thought to be caused by an infection; however, Cogan's syndrome is currently believed to be an autoimmune disorder [4,5].

3. Infectious hypothesis

Chlamydia psittaci has been isolated from a patient with Cogan's syndrome [21], and serological evidence of a recent Chlamydia trachomatis infection was reported in 4 of 13 patients [5].

The genus *Chlamydia* is comprised 2 species, *Chlamydia trachomatis* and *Chlamydia psittaci*. *Chlamydia trachomatis* is responsible for a variety of ocular and genital infections in humans [22–25]. *Chlamydia psittaci*, which is generally associated with animals, may occasionally cause ocular infections in humans also [26,27]. A research group at the National Institute of Health found that patients with Cogan's syndrome had significantly higher titres of antibodies to *Chlamydia trachomatis* [5]. Ljungstrom et al. reported a patient with Cogan's syndrome who had a fourfold increase in their serum IgG antibody titre to *Chlamydia pneumoniae* [28].

Furthermore, it has been reported that *Chlamydia* infections are related to vascular injury, such as arteriosclerosis and vasculitis. A relationship between a previous *Chlamydia* infection and coronary artery disease is supported by seroepidemiological studies. It has been suggested that the bacteria adhere to endothelial cells because *Chlamydia pneumoniae* are detected in atherosclerotic plaques by both polymerase chain reaction and culture [29]. Infectious causes have also been suggested for *Borrelia* species, but not proven [15].

4. Immunologic theory

Other study results indicate an autoimmune pathogenesis for Cogan's syndrome. A decade ago, antibodies directed against a corneal antigen or constituents of the inner ear were detected by multiple groups [30–33].

Lymphocyte activation has reportedly been demonstrated when the patient's lymphocytes are exposed to corneal and inner ear antigens, suggesting the presence of cell-mediated autoimmune reactivity [34–36].

The presence of auto-antibodies against endothelial antigens found in some patients with Cogan's syndrome adds further evidence for the autoimmune nature of this disease [37].

Antibodies against a peptide antigen (Cogan peptide) have been found in sera from patients with Cogan's syndrome. This peptide antigen shares sequence homology with CD148 and connexin 26, which are expressed on endothelial cells and in the inner ear [37]. Antibodies directed against the Cogan peptide showing similarity with auto-antigens, including CD148, were identified. The same antibodies also are bound to connexin 26, which has been implicated in congenital deafness. It is noteworthy that these antibodies are able to transfer the disease to animals. After passive transfer of antibodies directed against the Cogan peptide into Balb/c mice, antibodies are localised within the cochlea of the tested animals, whereas antibodies against an irrelevant peptide did not bind to cochlear cells (Figs. 1 and 2). Also a rabbit immunised with a different peptide derived from CD 148 developed hearing loss and interstitial keratitis. The induction of clinical features of Cogan's disease in animals after either passive transfer of peptide-specific autoantibodies or active immunisation with autoantigen peptides, indicates that Cogan's syndrome is an autoimmune disease [37].

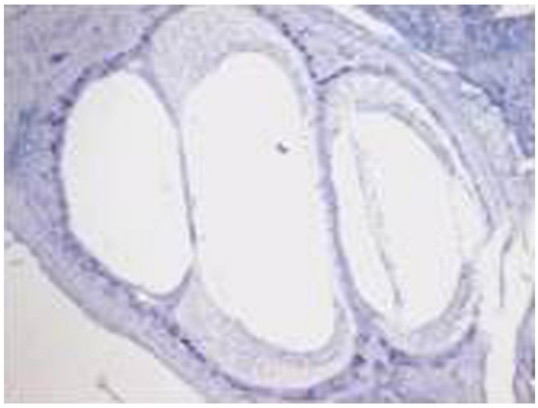

Fig. 1. Pathogenicity of antibodies against the Cogan peptide: murine cochlea of Balb/c mice exposed to antibodies directed against an irrelevant peptide (negative control). Taken from Lancet 2002; 360: 915–21.

Please cite this article as: Greco A, et al, Cogan's syndrome: An autoimmune inner ear disease, Autoimmun Rev (2012), http://dx.doi.org/10.1016/j.autrev.2012.07.012

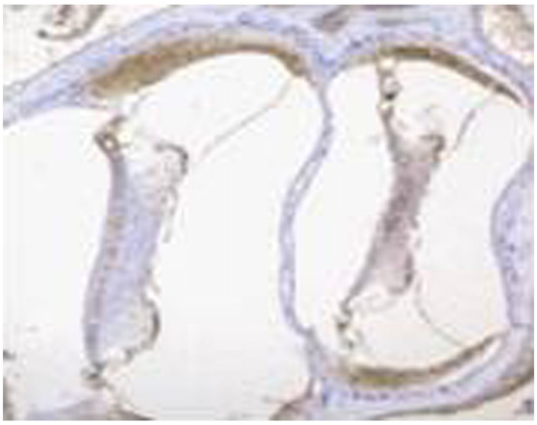

Fig. 2. Pathogenicity of antibodies against the Cogan peptide: murine cochlea of Balb/c mice exposed to antibodies directed against the Cogan peptide.
Taken from Lancet 2002; 360: 915–21.

Recent evidence strongly suggests that Cogan's syndrome is an autoimmune disease [34,38] that is mediated by a hypersensitive response to one or more infectious agents associated with vasculitis. Several authors have noted an immediately preceding upper respiratory tract infection. Thus, it is quite probable that a viral infection prompts an antibody response that develops a cross-immunity with similar proteins present in the audiovestibular system, eye, and occasionally, other organs as well [39].

The relationship between Cogan's syndrome and the manifestations of autoimmune sensorineural hearing loss described by McCabe in 1979 [40] also remain unclear. Anti-Hsp70 antibodies have been suggested as a marker of the autoimmune origin of hearing loss [41].

Anti-neutrophil cytoplasmic auto-antibodies (ANCA) have recently been identified in patients with some forms of systemic vasculitis, such as Wegener's granulomatosis, Churg–Strauss syndrome and polyarteritis nodosa [42]. After the discovery of ANCA, myeloperoxidase (MPO) and proteinase 3 (PR3) were identified as the two major antigens [43]. Normally, MPO and PR3 are localised intracellularly; however, when neutrophils are pre-activated by pro-inflammatory cytokines, these enzymes become expressed on the cell surface and are accessible to circulating ANCA. These antibodies may be involved in the immune pathogenesis of vasculitis by activation of primed neutrophils, leading to the release of lytic enzymes [44].

Tervaert et al. [45] reported one case of Cogan's syndrome that was also positive for myeloperoxidase-anti-neutrophil cytoplasmic auto-antibodies (ANCA) and anti-human leukocyte elastase-ANCA. Yamanishi et al. [46] also described a case of atypical Cogan's syndrome associated with anti-neutrophil cytoplasmic auto-antibodies (ANCA). To date, five cases of Cogan's syndrome associated with ANCA have been reported [46,47], and two of them also showed ANCA-related glomerulonephritis.

Previously, Cheson et al. reviewed 53 cases of Cogan's syndrome [6]; 10/18 vessel or muscle biopsy specimens showed inflammatory vascular changes, of which four were considered to be diagnostic of polyarteritis in large and medium sized arteries. A common pathological feature of ANCA-associated vasculitis is necrotising vasculitis of small vessels [48]; therefore, arteries of all sizes may be affected in Cogan's syndrome.

The existence of a population of deficient naive cytotoxic T cells may be implicated in a possible deficiency of the cytotoxic mechanisms necessary for the antigen response that triggers this process [49]. This finding provides additional support for a cell-mediated type IV response [50].

Rheumatoid factor, anti-nuclear antibodies and diminished complement levels have also been detected in a minority of patients with Cogan's syndrome, suggesting that immune mechanisms are involved [7].

5. Therapeutic considerations

Treatment of Cogan's syndrome is difficult, and the only information we find in the literature is based upon clinical case reports, as no organised series of treatments have been published [51].

Medical treatment of Cogan's syndrome depends on how extensive the disease is at the time of diagnosis. In cases with only mild eye involvement, the treatment of choice is the application of topical glucocorticoids. When there is evidence of an inner ear pathology, a severe infection of the eye or systemic vasculitis, immunosuppressive therapy is used.

The first choice in immunosuppressive therapy is glucocorticoids (ex. prednisolone 1 mg/kg). Hearing improves significantly after treatment with intravenous methylprednisolone [15].

When a limited vasculitis results in labyrinthine ischaemia, a beneficial response to steroid treatment can be predicted. Over the long-term, the organ of Corti can degenerate, and fibrosis and osteoneogenesis can develop within the perilymphatic space; in such cases, significant improvement should not be expected.

Systemic vasculitis complicates Cogan's syndrome and should be treated initially with prednisone and occasionally, cytotoxic agents. Aortic insufficiency can be controlled with the administration of prednisone and surgical replacement of the aortic valve [52].

Nevertheless, corticosteroids have proven to be of short-term benefit; however, they can also be associated with side effects. Some authors have noted that hearing could be stabilised with corticosteroid treatment, but total bilateral vestibuloauditory dysfunctions may occur and deafness could not be prevented [53,54]. In cases of treatment failure or corticosteroid-sparing therapy, other immunosuppressive drugs can be used, such as cyclophosphamide [55], azathioprine, methotrexate [56], cyclosporine and tumour necrosis factor-alpha blockers [57,58].

The TNF-alpha blockers are a category of immunosuppressive agents that represent a recent novel therapeutic option for Cogan's syndrome [59].

Etanercept is a synthetic protein that binds TNF-alpha and inhibits its activity. It is not effective in preserving or improving hearing loss, however, it does improve word identification and recognition [60].

Infliximab is a chimeric monoclonal antibody directed against TNF-alpha and appears to be effective in inducing and maintaining remission in patients with therapy-resistant Cogan's syndrome [59]. Infliximab may be used as an alternative therapy for Cogan's syndrome, especially in cases of corticosteroid and immunosuppressive therapy failure. However, treatment may be more effective when initiated at an early stage of the disease, primarily for inner ear disease, when the lesions are still reversible [51].

The use of Rituximab in systemic vasculitis and autoimmune diseases with an antibody-mediated aetiology has a strong rationale and is increasingly reported in the literature [61,62]. Rituximab is a chimeric human–mouse monoclonal antibody against the lymphocyte CD20 surface antigen, and treatment induces depletion of B lymphocytes by various mechanisms. These antibodies are thought to act in vivo primarily through the activation of antibody-dependent cell-mediated cytotoxicity, in addition to complement-dependent cytotoxicity; although direct growth inhibition and/or induction of apoptosis may also play a role [63].

Therefore, the effect of Rituximab on B cells may help to avoid deafness and the need for cochlear implants in severe cases. It may also significantly reduce the number of medications necessary to control the multiple manifestations of this syndrome. We recommend a four week division of the overall drug dosing cycle, as it appears to be particularly safe, even though we do not recommend the use of this drug as a first line therapy [64].

There are also concerns that the therapeutic use of anti-TNF alpha agents may be associated with the development of cancer and lymphomas [65]. In recent years, a rapid growing interest in a possible

Please cite this article as: Greco A, et al, Cogan's syndrome: An autoimmune inner ear disease, Autoimmun Rev (2012), http://dx.doi.org/10.1016/j.autrev.2012.07.012

stem cell-based cellular therapy for autoimmune diseases has emerged. Further studies are required to elucidate the efficacy and long-term safety prior to translation of this approach from in vitro experiments into clinical usage [66].

6. Conclusions

Cogan's syndrome is a rare autoimmune vasculitis. Although it is the prototype immune-mediated inner ear disease, the variability of ocular and audiovestibular clinical manifestations complicates its diagnosis, which should be suspected whenever there is a close temporal association between ocular abnormalities and cochleovestibular symptoms.

However, the application of a study protocol including MRI and a series of immunological tests may facilitate the prognosis of the auditory injury; thereby, opening new lines of research focusing on the patho-physiological mechanisms of the disease.

Corticosteroids are the first line of treatment, and it is argued that they can aid in the recovery of hearing if given early in the disease course. Immunosupressive drugs, such as methotrexate, azathioprine, cyclosporine and cyclophosphamide, have all been used with varying degrees of success. However, in the absence of controlled trials, there are no definitive therapeutic recommendations.

Patients without systemic disease generally have a good prognosis and an average life expectancy. Patients who develop serious vasculitis, such as aortitis, have an increased risk of death due to complications. Therefore, early assessment and treatment for systemic inflammation are needed to prevent life threatening complications.

Take-home messages

- Cogan's syndrome is a rare autoimmune vasculitis characterised by ocular and vestibuloauditory dysfunctions, and often by systemic disease as well. Its aetiology includes infection and autoimmunity. Vasculitis is considered the pathological mechanism. Histopathological examination of corneal tissue and cochlea shows lymphocytic and plasma cell infiltration, suggesting a cell-mediated reaction.
- Due to the possible autoimmune pathogenesis of this disease, the first choice in immunosuppressive therapy is glucocorticoids. In case of corticosteroid treatment failure, other immunosuppressive drugs can be used as cyclophosphamide, azathioprine, methotrexate and cyclosporine.
- Tumour necrosis factor (TNF)-alpha blockers like etanercept, infliximab and rituximab are a category of immunosuppressive agents representing a novel therapeutic option in Cogan's syndrome. In recent years, a rapid growing interest in a possible stem cell-based cellular therapy for autoimmune diseases has emerged. Further studies are required to elucidate the efficacy and long-term safety prior to translation of this approach from in vitro experiments into clinical usage.

References

[1] Cogan D. Syndrome of non-syphilitic interstitial keratitis and vestibuloauditory symptoms. Arch Ophthalmol 1945;33:144-9.
[2] Cody DTR, Williams HL. Cogan's syndrome. Laryngoscope 1960;70:447-75.
[3] Cundiff J, Kansal S, Kumar A, Goldstein DA, Tessler HH. Cogan's syndrome: a cause of progressive hearing deafness. Am J Otolaryngol 2006;27:68-70.
[4] Vollertsen RS, McDonald TJ, Younge BR, Banks PM, Stanson AW, Ilstrup DM. Cogan's syndrome: 18 cases and a review of the literature. Mayo Clin Proc 1986;61:344-61.
[5] Haynes BF, Kaiser-Kupfer MI, Mason P, Fauci AS. Cogan syndrome: studies in thirteen patients, long-term follow-up, and a review of the literature. Medicine 1980;59:426-41.
[6] Cheson BD, Bluming AZ, Alroy J. Cogan's syndrome: a systemic vasculitis. Am J Med 1976;60:549-55.
[7] Vollersten R. Vasculitis and Cogan's syndrome. Rheum Dis Clin North Am 1990;16:433-8.
[8] McCallum RM, Allen NB, Cobo LM, Weber BA, Haynes BF. Cogan's syndrome: clinical features and outcomes. Arthritis Rheum 1992;35(Suppl.):S51.
[9] Scully RE, Mark EJ, McNeely WF, Ebeling SH. Weekly clinicopathological exercises. N Engl J Med 1999;340:635-41.
[10] Ferrari E, Taillan B, Garnier G, Dor V, Morand P, Dujardin P. Manifestations cardiovasculaires du syndrome de Cogan. A propos d'un cas. Arch Mal Coeur 1992;85:913-6.
[11] Bicknell JM, Holland JV. Neurologic manifestations of Cogan's syndrome. Neurology 1978;28:278-81.
[12] Chynn EW, Jacobiec FA. Cogan's syndrome: ophthalmic, audiovestibular, and systemic manifestations and therapy. Int Opthalmol Clin 1996;36:61-72.
[13] Thomas HG. Case report: clinical and radiological features of Cogan's syndrome non-syphilitic interstitial keratitis, audiovestibular symptoms and systemic manifestations. Clin Radiol 1992;45:418-21.
[14] Ho AC, Roat MI, Venbrux A, Hellmann DB. Cogan's syndrome with refractory aortitis and mesenteric vasculitis. J Rheumatol 1999;26:1404-7.
[15] Van Doornum S, McColl G, Walter M, Jennens I, Bhathal P, Wicks IP. Prolonged prodrome, systemic vasculitis, and deafness in Cogan's syndrome. Ann Rheum Dis 2001;60:69-71.
[16] Casselman JW, Majoor MH, Albers FW. MR of the inner ear in patients with Cogan syndrome. AJNR Am J Neuroradiol 1994;15:131-8.
[17] Broughton SS, Meyerhoff WE, Cohen SB. Immune-mediated inner ear disease: 10-year experience. Semin Arthritis Rheum 2004;34:544-8.
[18] Gluth MB, Baratz KH, Matteson EL, Driscoll CL. Cogan syndrome: a retrospective review of 60 patients throughout a half century. Mayo Clin Proc 2006;81:483-8.
[19] Raza K, Karokis D, Kitas GD. Cogan's syndrome with Takayasu's arteritis. Br J Rheumatol 1998;37:369-72.
[20] St. Clair EW, McCallum RM. Cogan's syndrome. Curr Opin Rheumatol 1999;11:47-52.
[21] Darougar S, John AC, Viswalingam M, Cornell L, Jones BR. Isolation of *Chlamydia psittaci* from a patient with interstitial keratitis and uveitis associated with otological and cardiovascular lesions. Br J Ophthalmol 1978;62:709-14.
[22] Jones BR. Trachoma and allied diseases of the eye. Trans Ophthalmol Soc U K 1961;81:367-78.
[23] Jones BR. Ocular syndromes of TRIC-virus infection and their possible genital significance. Br J Vener Dis 1964;40:3–18.
[24] Lancet, Editorial. Chlamydiae and genital infection. Lancet 1973;l:703.
[25] Lancet, Editorial. Chlamydial infections of the eye. Lancet 1977;2:857-8.
[26] Ostler HB, Schachter J, Dawson CR. Acute follicular conjunctivitis of epizootic origin. Arch Ophthalmol 1969;82:587-91.
[27] Schachter J, Arnstein P, Dawson CR, Hanna L. Human follicular conjunctivitis caused by infection with a psittacosis agent. Proc Soc Exp Biol Med 1968;127:292-5.
[28] Ljungstrom L, Franzen C, Schlaug M, Elowson S, Viidas U. Reinfection with Chlamydia pneumoniae may induce isolated and systemic vasculitis in small and large vessels. Scand J Infect Dis 1997;104(Suppl.):37-40.
[29] Ikeda M, Okazaki H, Minota S. Cogan's syndrome with antineutrophil cytoplasmic autoantibody. Ann Rheum Dis 2002;61:761-2.
[30] Majoor MHJM, Albers FWJ, Van Der Gaag R, Gmelig-Meyling F, Huizing EH. Corneal autoimmunity in Cogan's syndrome? Report of two cases. Ann Otol Rhinol Laryngol 1992;101:679-84.
[31] Pouchot J, Vinceneux P, Bouccara D, Sterkers O, Bodelet B. Methotrexate as a steroid-sparing agent in Cogan's syndrome: comment on the concise communication by Richardson. Arthritis Rheum 1995;38:1348.
[32] Ben Taarit C, Turki S, Chaabouni L, Moalla M, Ben Maiz H. Association d'un syndrome de Cogan et d'une polyarthrite rheumatoid. Rev Med Interne 1996;17:860-1.
[33] Froehlich F, Fried M, Gonvers JJ, Saraga E, Thorens J, Pecoud A. Association of Crohn's disease and Cogan's syndrome. Dig Dis Sci 1994;39:1134-7.
[34] Brinkman CJ, Broekhuyse RM. Cell-mediated immunity after retinal detachment as determined by lymphocyte stimulation. Am J Ophthalmol 1978;86:260-5.
[35] Hughes GB, Kinney SE, Barna BP, Tomsak RL, Calabrese LH. Autoimmune reactivity in Cogan's syndrome: a preliminary report. Arch Otolaryngol Head Neck Surg 1983;91:24-32.
[36] Peeters GJ, Cremers CW, Pinckers AJ, Hoefnagels WHL. Atypical Cogan's syndrome: an autoimmune disease? Ann Otol Rhinol Laryngol 1986;95:173-5.
[37] Lunardi C, Bason C, Leandri M, Navone R, Lestani M, Millo E, et al. Autoantibodies to inner ear and endothelial antigens in Cogan's syndrome. Lancet 2002;360:915-21.
[38] Schuknecht HF. Ear pathology in autoimmune diseases. Adv Otorhinolaryngol 1991;46:50-70.
[39] Fisher ER, Hellstrom HR. Cogan's syndrome and systemic vascular disease. Arch Pathol 1961;72:96–116.
[40] McCabe BF. Autoimmune sensorineural hearing loss. Ann Otol 1979;88:585-9.
[41] Bonaguri C, Orsoni JG, Zavota L, Monica C, Russo A, Pellistri I, et al. Anti-68 kDa antibodies in autoimmune sensorineural hearing loss: are these autoantibodies really a diagnostic tool? Autoimmunity 2007;40:73-8.
[42] Jennette JC, Falk RJ. Antineutrophil cytoplasmic autoantibodies and associated diseases: a review. Am J Kidney Dis 1990;15:517-29.
[43] Lochman I, Kral V, Lochmanova A, Lupac J, Cebecauer L. ANCA in the diagnosis of neutrophil-mediated inflammation. Autoimmun Rev 2011;10:295-8.
[44] Falk RJ, Terrell R, Charles LA, Jennette JC. Anti-neutrophil cytoplasmic autoantibodies induce neutrophils to degranulate and produce oxygen radicals. Proc Natl Acad Sci U S A 1990;87:4115-9.
[45] Tervaert JWC, Mulder L, Stegeman C, Elema J, Huitema M, The H, et al. Occurrence of autoantibodies to human leucocyte elastase in Wegener's granulomatosis and other inflammatory disorders. Ann Rheum Dis 1993;52:115-20.
[46] Yamanishi Y, Ishioka S, Takeda M, Maeda H, Yamakido M. Atypical Cogan's syndrome associated with antineutrophil cytoplasmic autoantibodies. Br J Rheumatol 1996;35:601-3.

Please cite this article as: Greco A, et al, Cogan's syndrome: An autoimmune inner ear disease, Autoimmun Rev (2012), http://dx.doi.org/10.1016/j.autrev.2012.07.012

[47] Brijker F, Magee CC, Tervaert JW, O'Neill S, Walshe JJ. Outcome analysis of patients with vasculitis associated with antineutrophil cytoplasmic antibodies. Clin Nephrol 1999;52:344-51.
[48] Lepse N, Abdulahad WH, Kallenberg CG, Heeringa P. Immune regulatory mechanisms in ANCA-associated vasculitides. Autoimmun Rev 2011;11:77-83.
[49] García Berrocal JR, Vargas JA, Ramírez-Camacho RA, González FM, Gea-Banacloche JC, et al. Deficiency of naive T cells in patients with sudden deafness. Arch Otolaryngol Head Neck Surg 1997;123:712-7.
[50] Dornhoffer JL, Arenberg JG, Arenberg IK, Shambaugh GE. Pathophysiological mechanisms in immune inner ear disease. Acta Otolaryngol 1997;256(Suppl.):30-6.
[51] Ghadban R, Couret M, Zenone T. Efficacy of Infliximab in Cogan's Syndrome. J Rheumatol 2008;35:2456-8.
[52] García Berrocal JR, Vargas JA, Vaquero M, Ramón y Cajal S, Ramírez-Camacho RA. Cogan's syndrome: an oculoaudiovestibular disease. Postgrad Med J 1999;75:262-4.
[53] Pleyer U, Baykal HE, Rohrbach JM, Bohndorf M, Rieck P, Reimann J, et al. Cogan I syndrome: too often detected too late? A contribution to early diagnosis of Cogan I syndrome. Klin Monbl Augenheilkd 1995;207:3–10.
[54] Migliori G, Battisti E, Pari M, Vitelli N, Cingolani C. A shifty diagnosis: Cogan's syndrome. A case report and review of the literature. Acta Otorhinolaryngol Ital 2009;29:108-13.
[55] Allen NB, Cox CC, Cobo M, Kisslo J, Jacobs MR, McCallum RM, et al. Use of immunosuppressive agents in the treatment of severe ocular and vascular manifestations of Cogan's syndrome. Am J Med 1990;88:296-301.
[56] Riente L, Taglione E, Berrettini S. Efficacy of methotrexate in Cogan's syndrome. J Rheumatol 1996;23:1830-1.
[57] Touma Z, Nawwar R, Hadi U, Hourani M, Arayssi T. The use of TNF-alpha blockers in Cogan's syndrome. Rheumatol Int 2007;27:995-6.
[58] Weyn T, Haine S, Conraads V. Cogan's syndrome with left main coronary artery occlusion. Cardiol J 2009;16:573-6.
[59] Fricker M, Baumann A, Wermelinger F, Villiger PM, Helbling A. A novel therapeutic option in Cogan disease? TNF-alpha blockers. Rheumatol Int 2007;27:493-5.
[60] Matteson EL, Choi HK, Poe DS, Wise C, Lowe VJ, McDonald TJ, et al. Etanercept therapy for immune-mediated cochleovestibular disorders: a multi-center open-label, pilot study. Arthritis Rheum 2005;53:337-42.
[61] Alcântara C, Gomes MJ, Ferreira C. Rituximab therapy in primary Sjögren's syndrome. Ann N Y Acad Sci 2009;1173:701-5.
[62] Dønvik KK, Omdal R. Churg–Strauss syndrome successfully treated with rituximab. Rheumatol Int 2011;31:89-91.
[63] Golay J, Lazzari M, Facchinetti V, Bernasconi S, Borleri G, Barbui T, et al. CD20 levels determine the in vitro susceptibility to rituximab and complement of B-cell chronic lymphocytic leukemia: further regulation by CD55 and CD59. Blood 2001;98:3383-9.
[64] Orsoni JG, Laganà B, Rubino P, Zavota L, Bacciu S, Mora P. Rituximab ameliorated severe hearing loss in Cogan's syndrome: a case report. Orphanet J Rare Dis 2010;16:5–18.
[65] Bobbio Pallavicini F, Caporali R, Sarzi-Puttini P, Atzeni F, Bazzani C, Gorla R, et al. Tumor necrosis factor antagonist therapy and cancer development: analysis of the LORHEN registry. Autoimmun Rev 2010;9:175-80.
[66] Ben-Ami E, Berrih-Aknin S, Miller A. Mesenchymal stem cells as an immunomodulatory therapeutic strategy for autoimmune diseases. Autoimmun Rev 2011;10:410-5.

Please cite this article as: Greco A, et al, Cogan's syndrome: An autoimmune inner ear disease, Autoimmun Rev (2012), http://dx.doi.org/10.1016/j.autrev.2012.07.012